Outbreak of mortality associated to thyroid hyperplasia in Emys orbicularis breeding program in Ebro Delta (Spain).

Martínez-Silvestre, A. (1), Verdaguer, I (1), Vidal, F. (2), Fortuño, L. (2), Franch, M.A. (2), Soler, J. (1), Velarde, R.(3).

- (1) CRARC (Catalonian Reptile and Amphibian Rescue Center) Masquefa, Spain.
- (2) Estacio Biologica Canal Vell. Parc Natural del Delta de l'Ebre. Deltebre, Spain.
- (3) Servei d'Ecopatologia de Fauna Salvatge. Departament de Medicina i Cirurgia Animal. Facultat de Veterinària. Universitat Autònoma de Barcelona. Bellaterra, Spain.



We present a case of an outbreak of mortality in a breeding facility of Emys orbicularis in the Ebro Delta (Tarragona, Spain). The scope of this program is to breed turtles of haplotype V for the reintroduction in their distribution area, especially in the natural park of the Ebro Delta (Martínez-Silvestre 1999). The breeding program began in 2006 and generates approximately 250 turtles each year (Vilardell et al. 2013).

Outbreak

From late October 2014 to mid-February 2015, a high mortality outbreak among zero to two years old turtles was observed. A mortality of 91% (334) out of 366) was calculated for the 2014 hatchlings. Clinical signs were soft shell, apathy and anorexia that appeared between 1 and 5 days before death. During the outbreak of mortality approximately 10 to 30 turtles died per week.

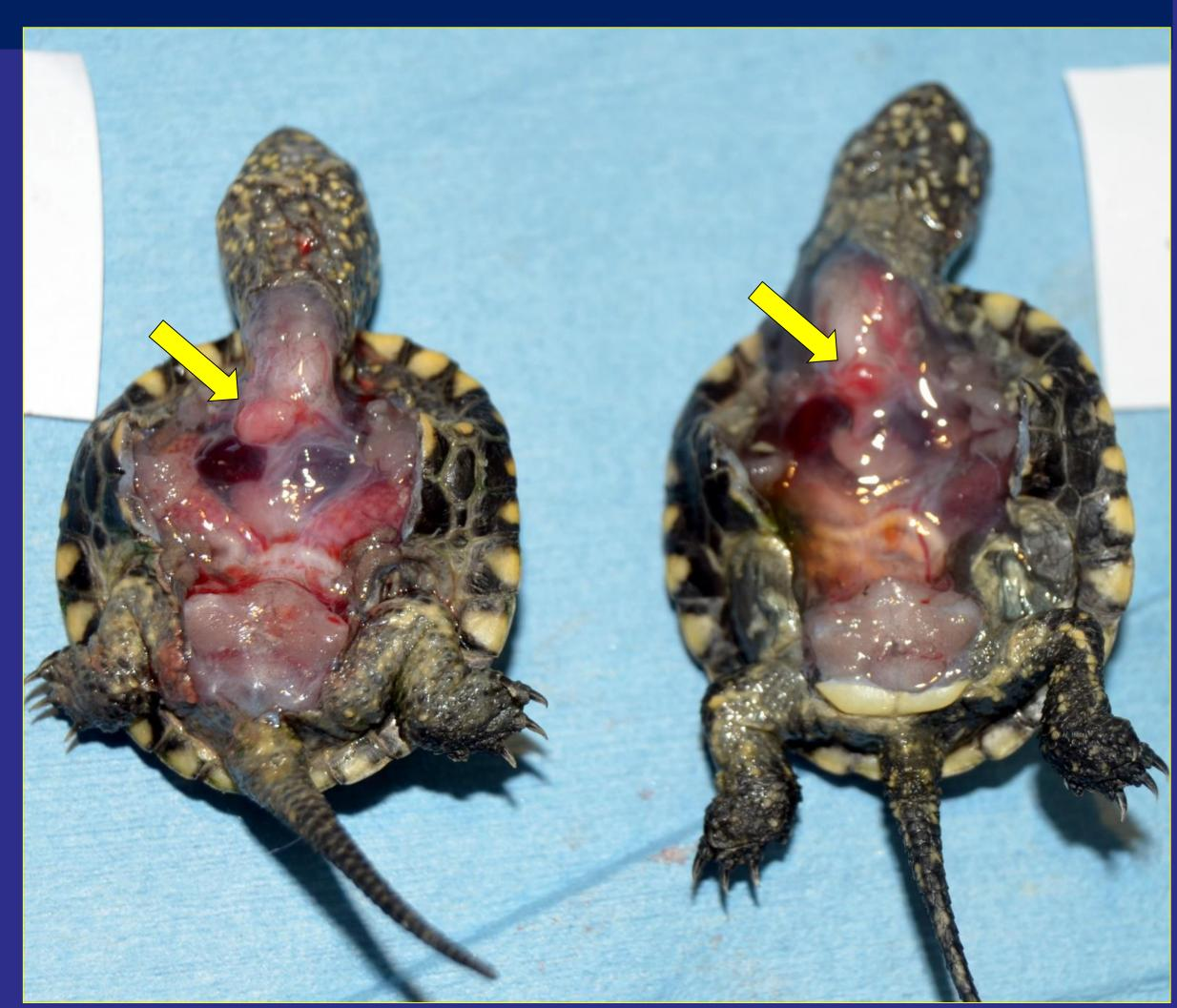

Fig. 1. One year old *Emys orbicularis* with enlarged thyroid glands (arrows).

At necropsy, all turtles had enlarged thyroid glands (about 2-3 times its normal size) (Fig.1). Histologically, thyroid follicles were lined by hypertrophic columnar epithelium and follicular lumina were mostly devoid of colloid (Fig. 2). In the kidneys, mild to moderate degeneration and tubular necrosis with mineralization of tubular epithelium was seen in all four animals (Figs. 3 and 4). The PCR conducted were all negative. Stenotrophomonas maltophilia was isolated in pure culture from a tissues pool from both animals tested.

Vet Control

The turtles were analyzed to determine the possible infectious causes through microbiological cultures of two selected animals with clinical signs. We collected samples of three more specimens for analysis by PCR: Coccidia, Herpesvirus and Ranavirus.

A postmortem examination of four sick recently dead turtles was performed. In each turtle thyroid, liver, kidney, intestine, stomach, thymus and parathyroid were collected. The samples were analyzed by histology staining them with hematoxylin and eosin, as well as Von Kossa.

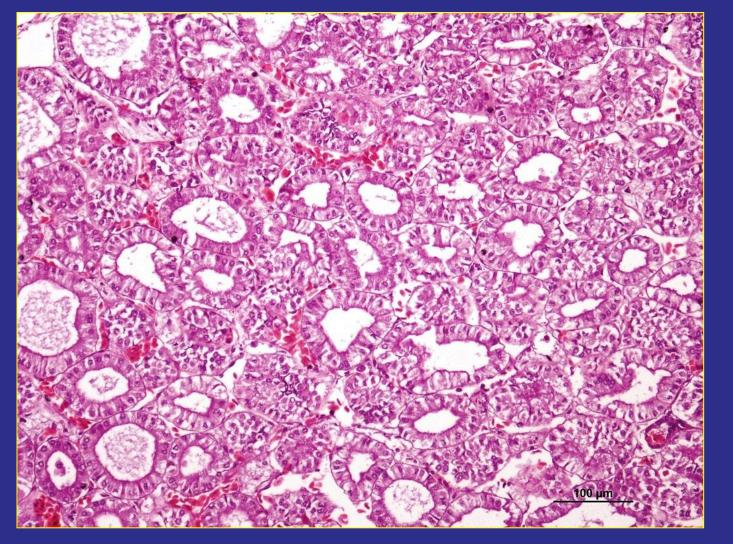

Fig. 2. Thyroid. Hematoxilin/Eosin stain. Diffusse follicular epithelial hypertrophy and hyperplasia. Only a few follicles have colloid production in their lumens.

(Environmental Ministery, Generalitat de Catalunya).

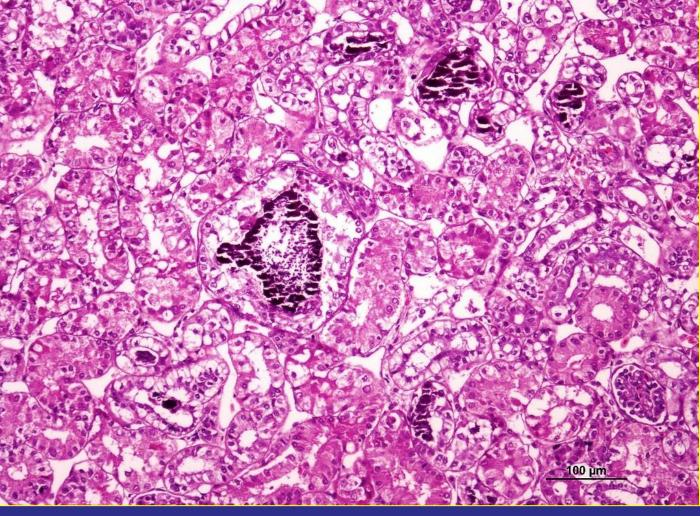

Fig. 3. Kidney. Hematoxilin/Eosin stain. Mild to moderate, mutifocal tubular degeneration and necrosis with mineralization of tubular epitelium.

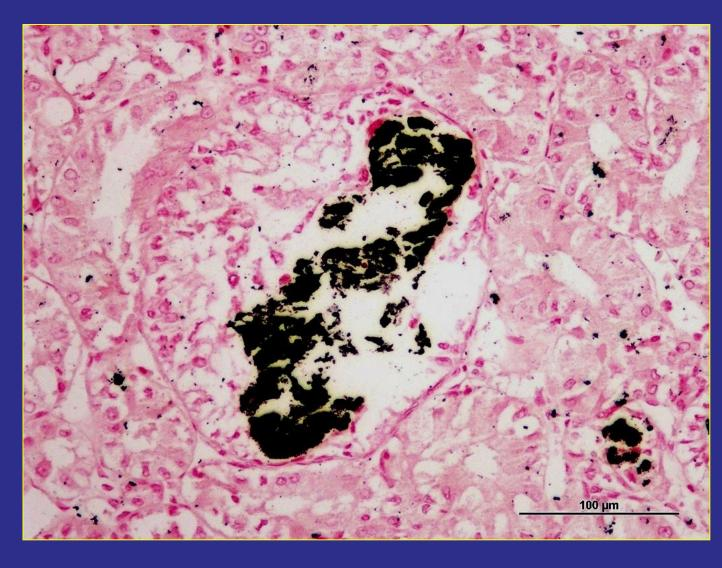

Results

Fig. 4. Kidney. Von Kossa stain showing multifocal tutbular calcinosis (black).

Stenotrophomonas maltophilia Non nefrotoxic Antibiotic test. S= sensible; l= intermedium; R= resistance

Penicilin G	ŀ
Ampicilin	F
Amoxicilin	ŀ
Amox+clavulani.	ļ.
Cefalexin	F
Cefoxitin	F
Cefoperazone	F
Cefovecine	F
Cefquinome	F
Eritromicin	F
Espiramicin	F
Clindamicin	ŗ
Lincomicin	
Ibafloxacin	
Difloxacin	
Enrofloxacin	5
Marbofloxacin	•
Pradofloxacin	•
Orbifloxacin	
Tetracicline	
Doxicicline	F
Sulfa+Trimetropim	
Nitrofurantoine	F
Rifampicin	F

Discussion:

The high mortality outbreak was associated with a thyroid gland hyperplasia, renal malfunction and opportunistic secondary bacterial infection. Infections, parasitic diseases and systemic illness are described in other aquatic turtles and in the european pond turtle even in natural habitats (Ayres & Acuña 2013; Aleksic-Kovacevic et al. 2014; Merchan & Martínez-Silvestre 1999). After a change of a home-made diet for a commercial diet (for suspected iodine deficiency or excess) and started a therapy with antibiotics following the antibiogram results to the affected turtles. Marbofloxacin was applied I.M., single in day, during 2 weeks. The outbreak resolved after five weeks of diagnosis. We can conclude that the european pond turtle Emys orbicularis has in its first years of life stricter requirements regarding feeding; and variations in the composition of his food can provoque outbreaks of mortality.

Acknowledgments: To Dr. Santiago Lavín (Universitat Autònoma de Barcelona) and Aïda Tarragó

Literature

- 1. Ayres, C. & Acuña, A. 2013. Abnormal winter activity and mortality associated in an Emys orbicularis population from Northwestern Spain. Symposium on Freshwater Turtles Conservation, Oporto: 48-49
- 2. Aleksic-Kovacevic, S., Ozvegy, J., Krstic, N., Rusval, M., Jakab, C., Stanimirovic, Z.& Becskei, Z. 2014. Skin and skeletal system lesions of European pond turtles (Emys orbicularis) from natural habitats. Acta Veterinaria Hungarica, DOI: 10.1556/AVet.2013.060.
- 3. Martínez-Silvestre, A. 1999. Libération de tortues en Espagne. La Tortue, 48: 34-35.
- 4. Merchán, M. & Martínez-Silvestre, A. 1999. *Tortugas de España.* Antiquaria. Madrid.
- 5. Vilardell, A., Soler Massana, J., Bertolero, A.& Ramos, S. 2013. Galapago europeo: proyectos en seis poblaciones de Cataluña. Quercus, 333: 57-63.